

Specimen No. 6538.—Liver. Multiple necrosis of the liver due to Bacillus enteritidis infection.



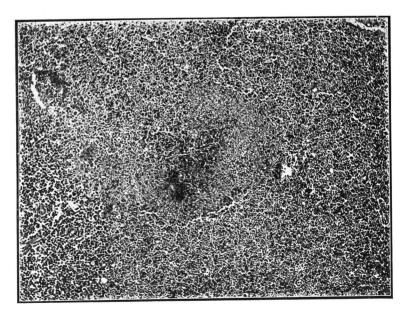

Specimen No. 4814.—Lymph Gland. A necrotic focus in the gland due to Bacillus enteritidis infection.

PLATE 3.

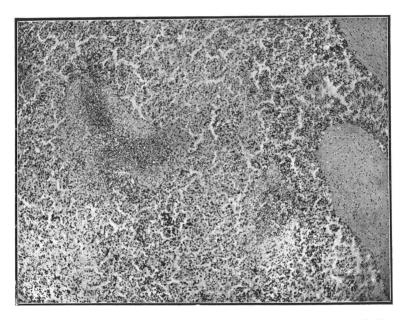

Specimen No. 3797.—Spleen. Necrotic foci with cellular infiltration similar to those seen in other organs in a case of Bacillus enteritidis infection in calves

[Viljoen and Martinaglia.]

PLATE 4.

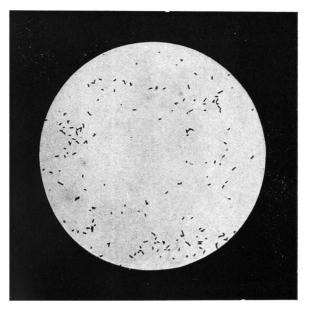

Bacillus enteritidis of calves. Pure culture. Magnified $500\times$.

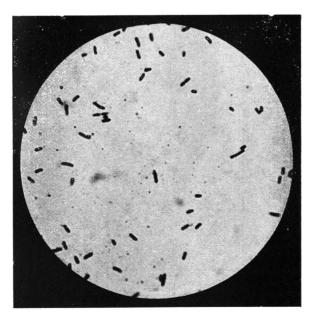

Bacillus enteritidis of calves. Pure culture. Magnified $1,250 \times$. Calf Paratyphoid.] [Viljoen and Martinaglia.

PLATE 5.



Four days old colonies of Calf Bacillus enteritidis on gelatine. Magnified $4\times$.

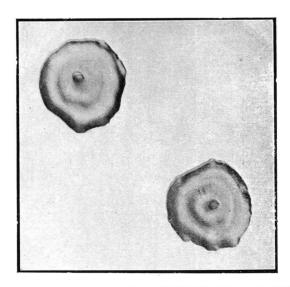

More thinly seeded four days old Calf Bacillus enteritidis colonies on gelatine. Magnified $4\times$.

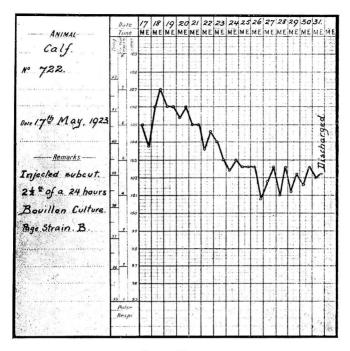

CHART No. 1.

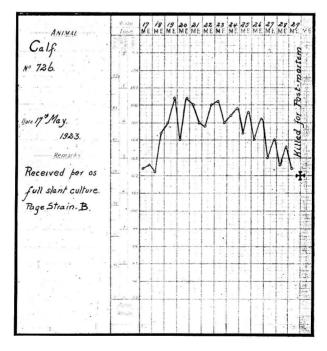

CHART No 2.

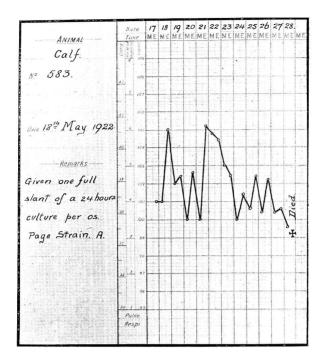

CHART No. 3.

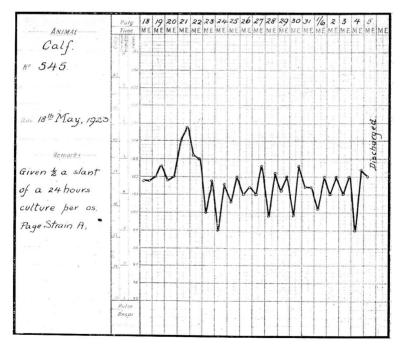

CHART No. 4.

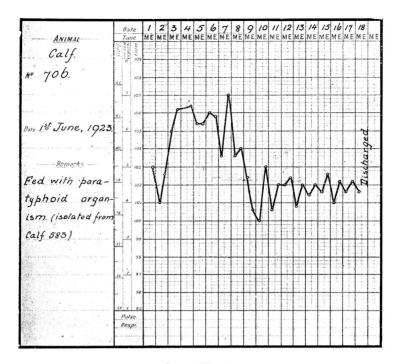

CHART No. 5.

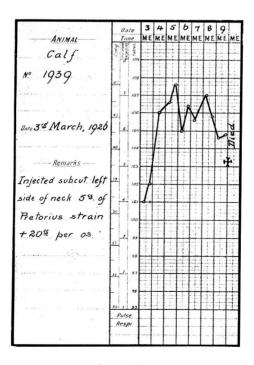

CHART No. 6.

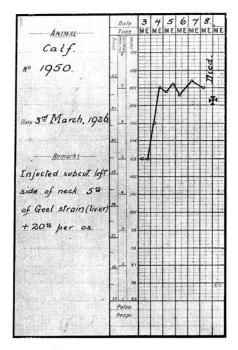

CHART No. 7.

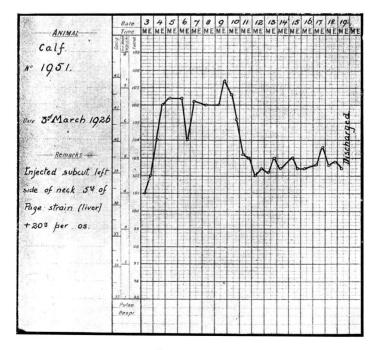

CHART No. 8.