

FIG. 1.—Lamb isolation cages,



FIG. 2.—Method of collecting faeces.

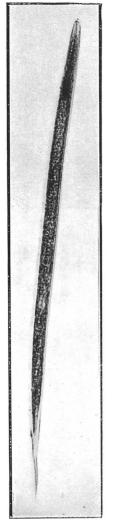



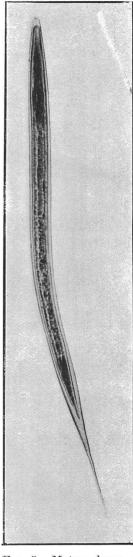

FIG. 3.—Mature larva of *Haemonchus contortus*.

FIG. 4.—Mature larva of Trichostrongylus instabilis.

FIG. 5.—Mature larva of Oesophagostomum columbianum.





FIG. 6.—Mature larva of Bunostomum trigonocephalum.

FIG. 6A.—Mature larva of Strongyloides papillosus.

FIG. 7.—Haemonchus contortus.

Oesophagostomiasis in Sheep.]



FIG. 8.—Trichostrongylus instabilis.

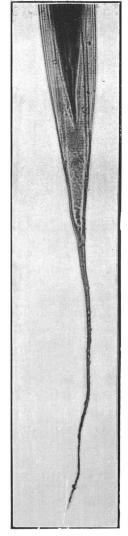

FIG. 9.—Oesophagostomum columbianum.



Fig. 10.—Bunostomum trigonocephalum.

FIG. 10A.—Strongyloides papillosus.



FIG. 11.-Sheep showing symptoms of "reksiekte."



A.-Before treatment.



B.—After treatment (three months).

FIG. 12.—Effect of Thymol enema on sheep infected with Oesophagostomum columbianum.

Oeso ha ost miasis in Sheep.]

Veglia,