© University of Pretoria - Veterinary Science:
Anatomy and Physiology



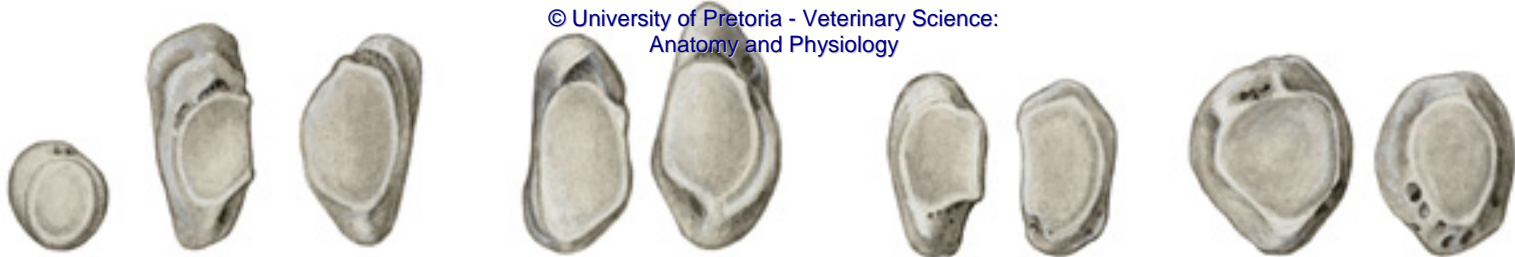

© University of Pretoria - Veterinary Science:
Anatomy and Physiology



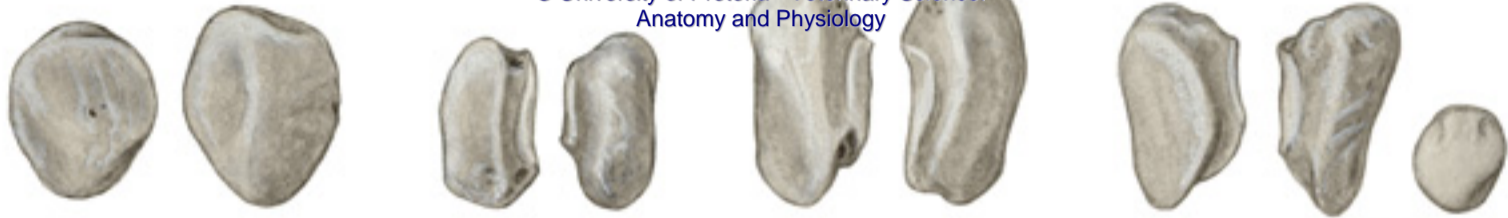

C. Seegers